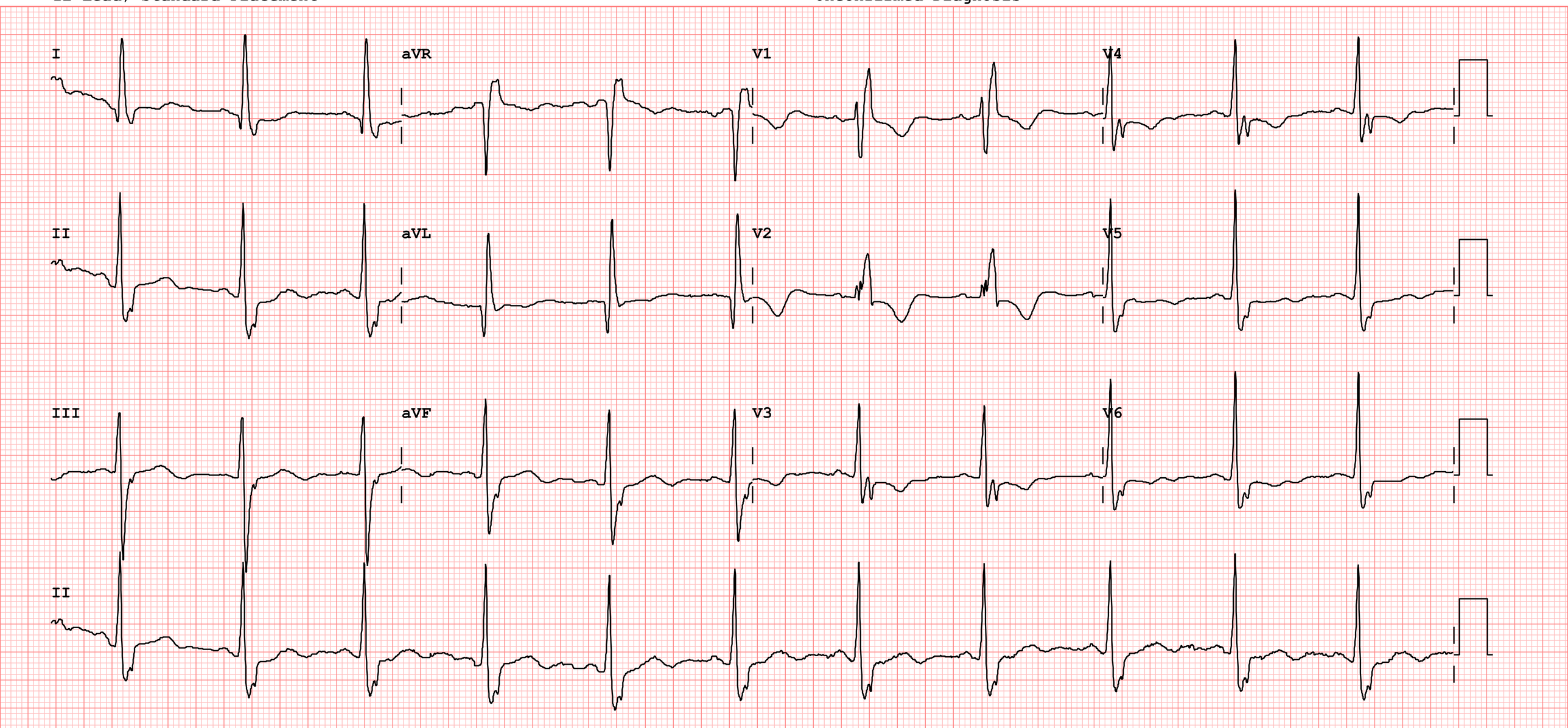
AVENENI ANNAMMA 30/08/2021 12:31:53

65 Years Female SRINIVASA HEART CENTRE,HNK,WGL.

Rate	68	. SINUS RHYTHM.....normal P axis, V-rate 50- 99
RR	882	. RIGHT BUNDLE BRANCH BLOCK.....QRSd>120, terminal axis(90,270)
PR	160	. LVH WITH IVCD AND SECONDARY REPOL ABNRM.....multi-criteria, wQRSd, abnr ST-T
QRSD	151	. BORDERLINE PROLONGED QT INTERVAL.....QTc >485mS
QT	468	
QTcB	498	
QTcF	488	
--AXIS--		
P	49	
QRS	18	
T	47	

- ABNORMAL ECG -

12 Lead; Standard Placement Unconfirmed Diagnosis



Device: Speed: 25 mm/sec Limb: 10 mm/mV Chest: 10.0 mm/mV F 60~ 0.15-150 Hz 100B CL P?